

Quiz Section
(Quiz No. 3, Vol. 01)
Antenatal Ultrasound

Dr. R. D. Kawade, Dr S. G. Gandage, Dr. V. D. Aironi

Case History

A 28 year old woman presented for antenatal ultrasound evaluation to Radiology department for the first time. On ultrasound examination: A single live intrauterine gestation of 19 weeks was found. The ultrasound images and photograph of abortus are given. What is your diagnosis?



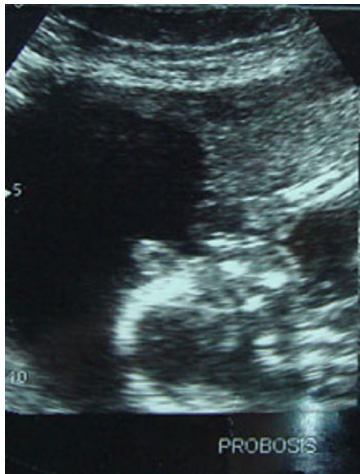

Figure 1: Antenatal ultrasound demonstrating section of fetal head



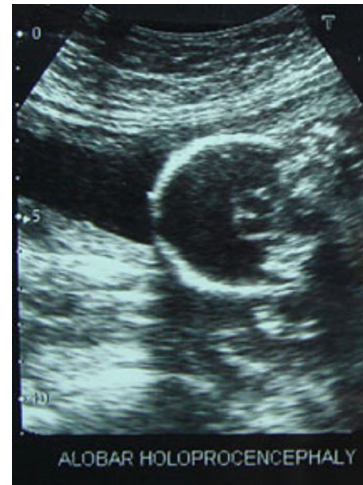

Figure 2: Antenatal ultrasound demonstrating coronal section of fetal head



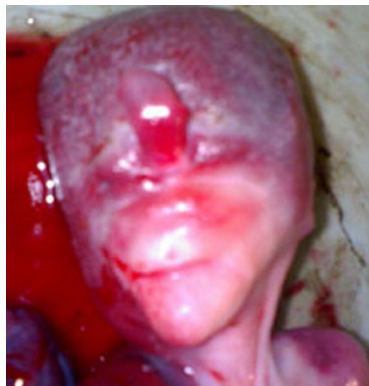

Figure 3: Photograph of the face of the abortus.